

Figure 1

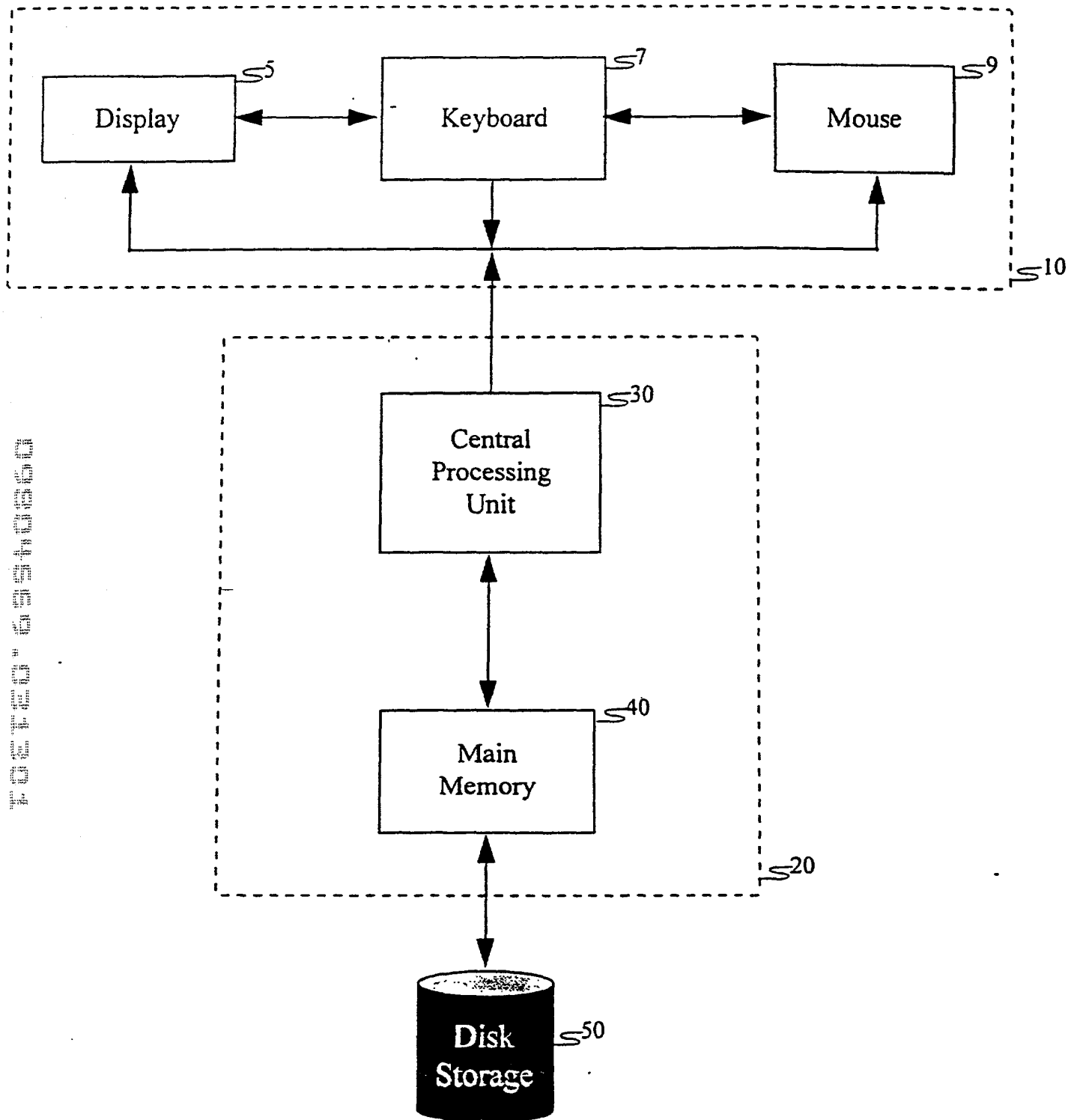

Figure 2



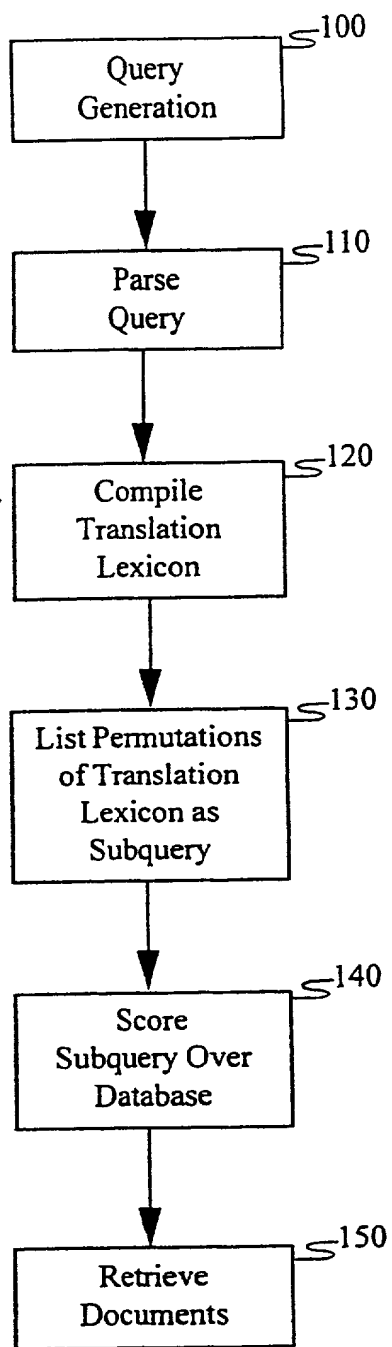

## Figure 3

\\*  
# 1  
\#  
BW report #22:  
\#  
\!  
-1 (pa view) ( ) T  
-1 (is) ( ) V  
-1 (compared) ( ) V  
-1 (to) ( ) P  
-1 (previous examination) ( ) T  
-1 (dated) ( ) V  
-1 (10 22 91) ( ) X  
\\$  
-1 (surgical clip) ( ) T  
-1 (are) ( ) V  
-1 (again) ( ) A  
-1 (seen) ( ) V  
-1 (along) ( ) P  
-1 (right mediastinum) ( ) T  
-1 (and) ( ) C  
-1 (right hilar region) ( ) T  
\\$  
-1 (are) ( ) V  
-1 (new surgical clip) ( ) T  
-1 (in) ( ) P  
-1 (distribution) ( ) T  
-1 (of) ( ) P  
-1 (circumflex artery) ( ) T  
-1 (as well as) ( ) C  
-1 (4 intact sternotomy wire) ( ) T  
\\$  
-1 (is) ( ) V  
-1 (persistent increased right paramediastinal opacity) ( ) T  
-1 (possibly) ( ) A  
-1 (related) ( ) V  
-1 (to) ( ) P  
-1 (previous radiation therapy) ( ) T  
\\$  
-1 (new plate like opacity) ( ) T  
-1 (are) ( ) V  
-1 (seen) ( ) V

Figure 4

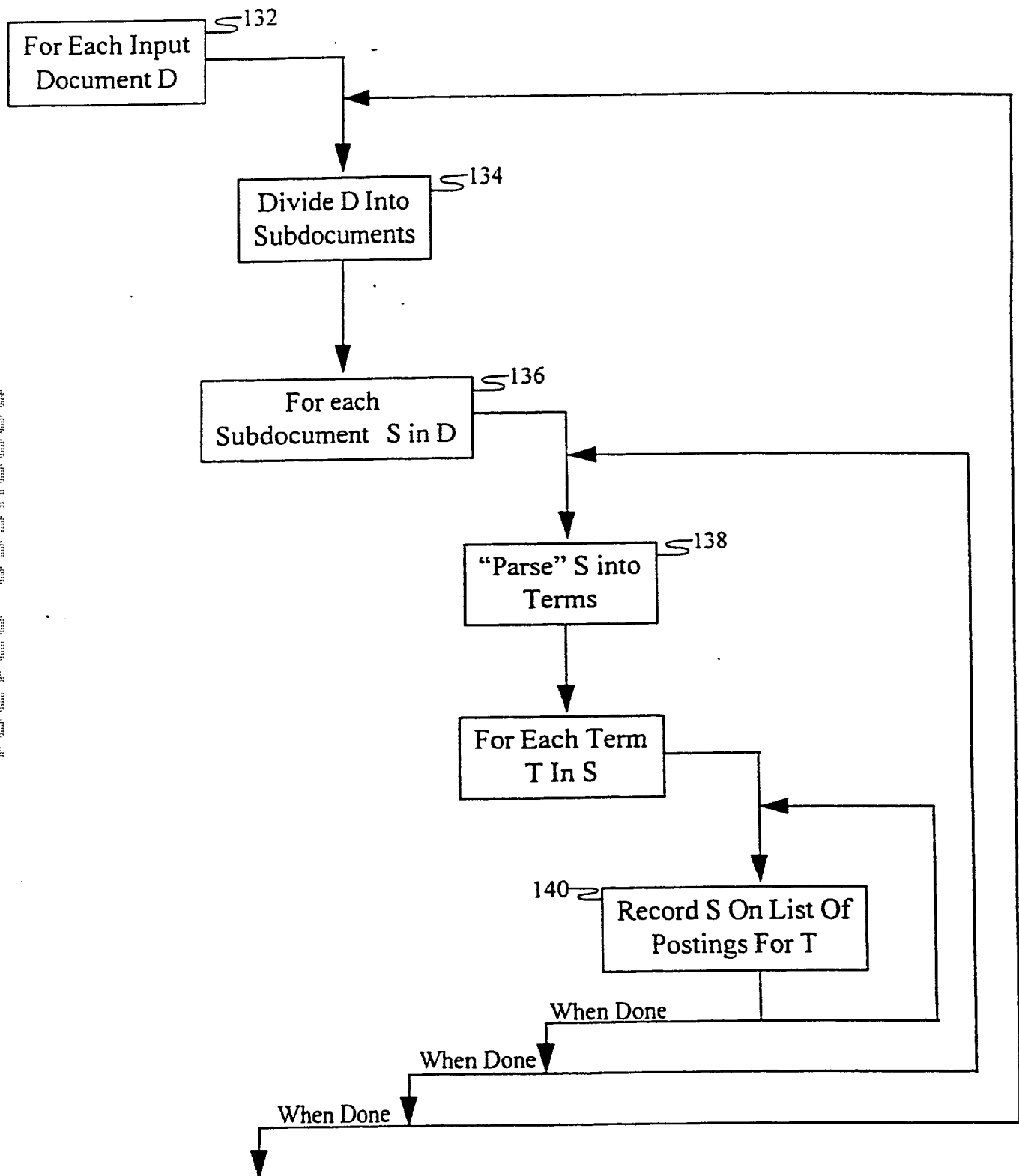

Figure 5

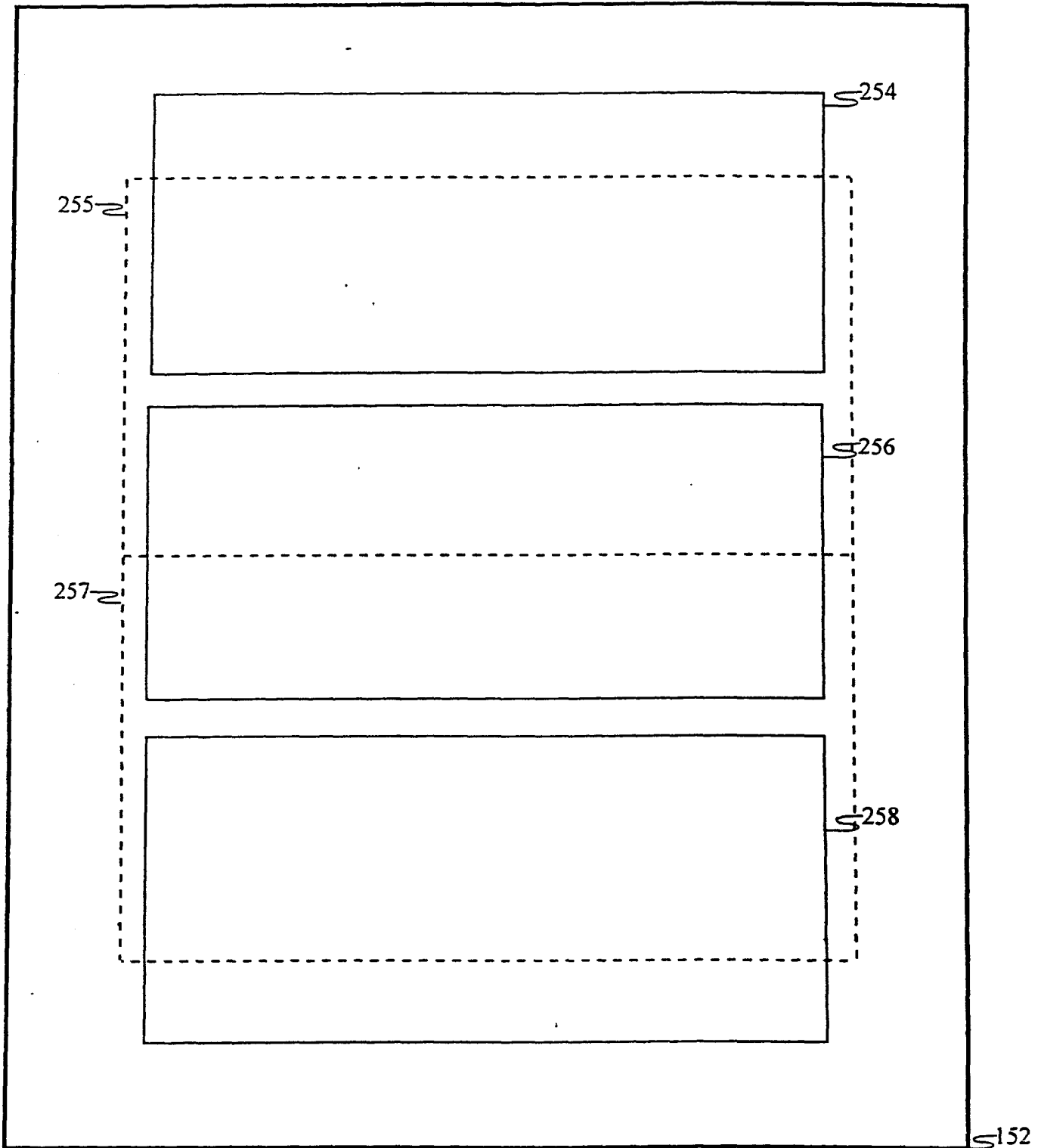

Figure 6

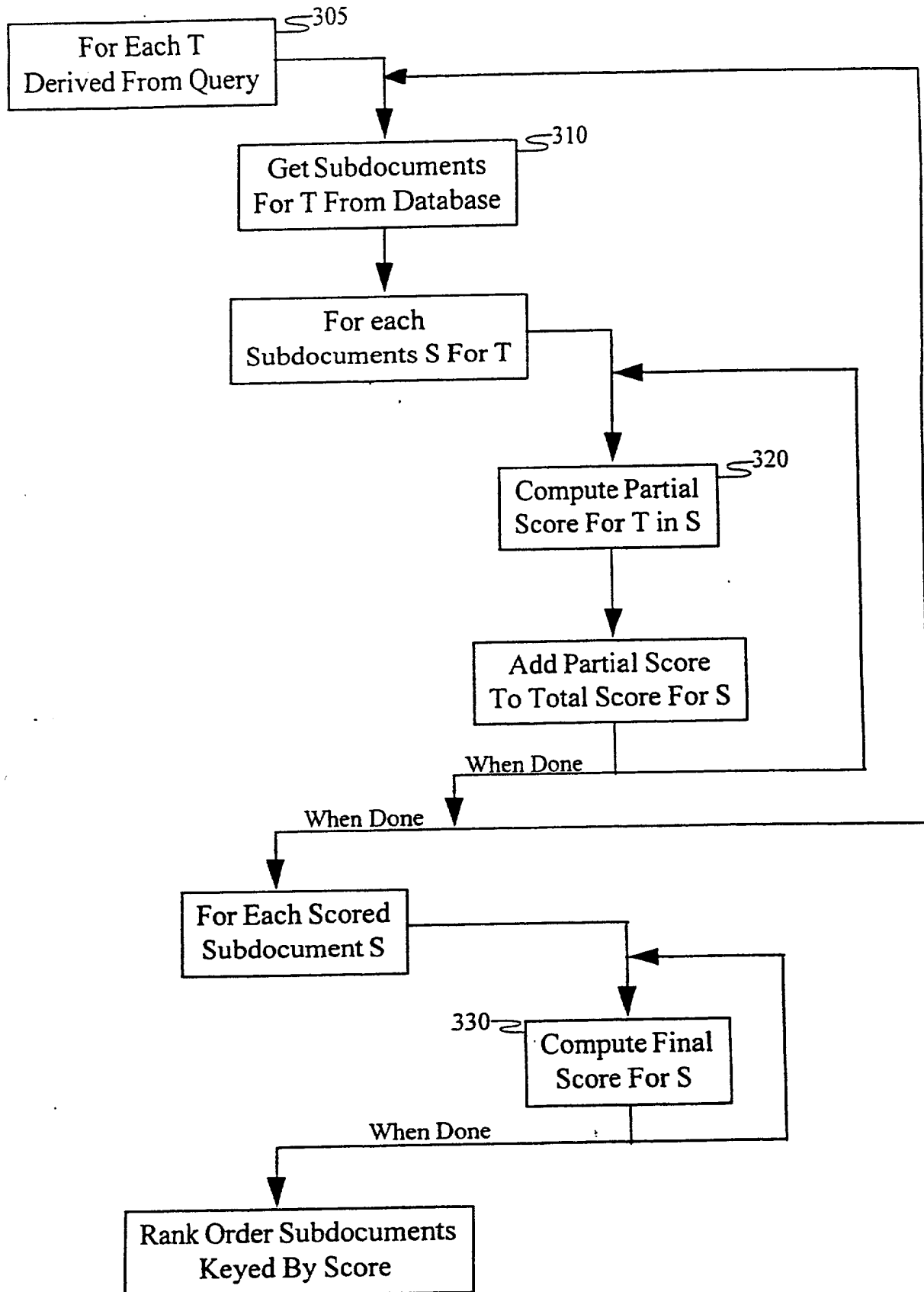

Figure 7

